MI

Medisight Imaging & Diagnostics

Digital X-ray · Ultrasound · CT · MRI

Prabhat Road, Lane 7, Erandwane, Pune 411004
Tel: +91 20 2567 3300
imaging@medisight.example

X-RAY CHEST AP VIEW

Patient Name	**: Master Aarav Kulkarni**	Accession No.	: MI-XR-26-10205
Age / Sex	: 4 Y / Male	Modality	: Digital radiography (DR)
Patient ID	: GMS-10236	Study Date	: 20/10/2026
Referred By	: Dr. Aniket Pawar	Reported	: 20/10/2026 01:30 PM

CLINICAL DETAILS

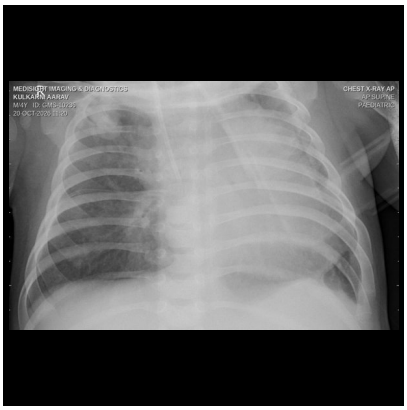
4-year-old with fever 3 days, cough and fast breathing.

FINDINGS

Patchy air-space opacities in the right mid and lower zones with peribronchial thickening. Left lung clear. Cardiothymic silhouette normal. No pleural effusion. No pneumothorax.

IMPRESSION

1. **Right-sided bronchopneumonia.**



Key image

Kindly correlate clinically. Not valid for medico-legal purposes.

Dr. Prasad Gokhale
MD (Radio-diagnosis), Consultant Radiologist